Dermoscopic Features of a Digital Myxoid Cyst

Dear Editor,

We report a case of a patient admitted to our Department presenting a typical digital myxoid cyst.

A 54-year-old man was referred by his general practitioner to the Department of Dermatology at our hospital due to the presence of an asymptomatic lesion on the third right toe. Physical examination revealed a rounded, red-bluish lesion in the eponychium less than 0.5 cm in diameter with a cystic appearance that secondarily caused a longitudinal depression in the nail plate (Figure 1).

Dermoscopy showed arboriform telangiectasias over white, bluish, and reddish-orange diffuse areas (Figure 2, a). Direct needle puncture with a 25-gauge needle and drainage was performed showing a clear gelatinous material (Figure 2, b), confirming the diagnosis of digital myxoid cyst. No recurrence was seen during the 9-month follow-up period.

A digital myxoid (or mucous) cyst is a benign recurrent cystic lesion of less than 1 cm in diameter and rounded or oval morphology typically located at the distal interphalangeal joint (DIJ) or eponychium in the digits. Digital myxoid cysts have a higher incidence in adult women and are more likely to be found on the fingers than on the toes, especially on the index finger of the dominant hand. Typically, digital myxoid cysts are recognized as unique asymptomatic lesions

Figure 1. Red-bluish lesion in the eponichyium.

and do not require treatment, although there can be multiple lesions in case of osteoarthritis (1,2).

Its etiology and pathogenesis remains unclear, although some theories indicate that myxoid cysts could appear as a result of a mucoid degeneration of the connective tissue, the exit of synovial fluid from the DIJ capsule, repetitive trauma, the herniation of tendon sheaths or synovial linings associated with degenerative joint diseases and osteophytes in the elderly, or due to an overproduction of mucin by fibroblasts (1,3,4). Furthermore, there is no treatment consensus nor a treatment algorithm for its management, although surgical excision has shown high cure rates

Dermoscopy is a non-invasive imaging technique that allows accurate diagnosis of the digital myxoid cyst. As reported in this case, dermoscopy examination facilitates identification of telangiectasias following different vascular patterns (arboriform, polymorphic, punctate, or linear vessels), reddish-violet lagoons, ulceration, and a bright-whitish reticulum that could be related to an increase in collagen (5,6).

Differential diagnosis mainly includes ganglion, Heberden's nodes associated with osteoarthritis, glomus tumors, and dermatofibromas (5). Treatment options range from observation (when there is no

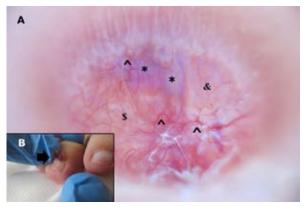

Firure 2 (a) and (b). Dermoscopy of the lesion.

symptomatology), puncture and drainage of the cyst and corticosteroid injections to surgical intervention with reported healing rates of 95%. Sclerotherapy, cryotherapy, CO_2 laser vaporization, infrared coagulation, caustic elimination, and manual compression of the cyst can also be used. Within non-surgical measures sclerotherapy has reported a 77% healing rate, followed by cryotherapy (72%), corticosteroid injections (61%), and manual compression (39%) (1,7).

In summary, we reported a case of a digital myxoid cyst in an adult patient presenting with its main characteristics and typical location. This cystic lesion must be considered in the differential diagnosis with other benign tumors. Dermatoscopy should be an essential diagnostic tool and must be taken into account in cases of doubtful diagnosis. Its value in the evaluation of tumor processes is already well-known but it cannot be ignored when assessing other skin lesions or cutaneous infections.

References:

- 1. Zuber TJ. Office management of digital mucous cysts. Am Fam Physician. 2001;64:1987-90.
- 2. Salerni G, Alonso C. Images in clinical medicine. Digital mucous cyst. N Engl J Med. 2012;366:1335.
- 3. Lin YC, Wu YH, Scher RK. Nail changes and association of osteoarthritis in digital myxoid cyst. Dermatol Surg. 2008;34:364-9.
- 4. Kim EJ, Huh JW, Park HJ. Digital mucous cyst: a clinical-surgical study. Ann Dermatol. 2017;29:69-73
- Chae JB, Ohn J, Mun JH. Dermoscopic features of digital mucous cysts: A study of 23 cases. J Dermatol. 2017;44:1309-12.

- 6. Salerni G, González R, Alonso C. Dermatoscopic pattern of digital mucous cyst: report of three cases. Dermatol Pract Concept. 2014;4:65-7.
- 7. Jabbour S, Kechichian E, Haber R, Tomb R, Nasr M. Management of digital mucous cysts: a systematic review and treatment algorithm. Int J Dermatol. 2017;56:701-8.

Benigno Monteagudo-Sánchez^{1,2}, Lucía Luiña-Méndez¹, Abián Mosquera-Fernández¹

¹University of A Coruña, Department of Health Sciences, Campus of Ferrol, Ferrol (A Coruña), Spain ²Department of Dermatology, University Hospital, Complex of Ferrol, Ferrol (A Coruña), Spain

Corresponding author:

Prof. Abián Mosquera Fernández, MD University of A Coruña – Department of Health Sciences San Ramón s/n 15471 Ferrol (A Coruña) Spain

abianmf@gmail.com

Received: April 16, 2018 Accepted: June 8, 2019