BREAST CANCER CONFORMAL (3-D) RADIOTHERAPY – A REPORT OF THE FIRST PATIENT AT THE UNIVERSITY HOSPITAL FOR TUMORS, ZAGREB, CROATIA

LIDIJA BEKETIĆ OREŠKOVIĆ, SEAD DŽUBUR, MLADEN SOLARIĆ, DINKO ČOVIĆ, IVAN BABIĆ and MIRKO ŠAMIJA

Department of Radiation Oncology, University Hospital for Tumors, Zagreb, Croatia

Summary

This report describes 3-D conformal radiotherapy in a female breast cancer patient. A postmenopausal patient was admitted to the Department of Radiation Oncology, University Hospital for Tumors, Zagreb, Croatia for adjuvant radiotherapy treatment after right breast segmentectomy. Patohistology was ductal carcinoma *in situ* grade II (TisN0M0). With standard 2-D simulation, a relatively large lung volume in the irradiation field was defined (central lung distance - CLD > 2.5 cm). We decided to apply conformal radiotherapy, for its ability of homogeneous dose application and minimum radiation exposure of the surrounding normal tissues. A dose of 50 Gy was delivered to the whole breast in 2 Gy fractions, followed by a «boost» dose to the tumor bed of 12.5 Gy in 2.5 Gy fractions using electron beams (12 MeV). The patient tolerated treatment without any significant sequelae. At control examinations after 3 and 6 moths, the patient was well, with no signs of the disease, with normal clinical inspection results and without any skin changes.

KEY WORDS: breast carcinoma, 3-D conformal radiotherapy

KONFORMALNA (3-D) RADIOTERAPIJA RAKA DOJKE – PRIKAZ PRVE PACIJENTICE U KLINICI ZA TUMORE, ZAGREB

Sažetak

U radu je prikazano provođenje 3-D konformalne radioterapije u bolesnice s karcinomom dojke. Bolesnica je primljena u Službu radioterapijske onkologije Klinike za tumore radi provođenja adjuvantne radioterapije nakon segmentektomije desne dojke. Postavljena patohistološka dijagnoza je duktalni karcinom in situ gr. II (TisN0M0). Klasičnom 2-D simulacijom utvrđeno je da u polje zračenja ulazi relativno veliki volumen pluća (centralna plućna distanca, CLD > 2.5 cm). Odlučeno je provesti konformalnu radioterapiju, koja omogućuje apliciranje homogenije doze zračenja i bolju zaštitu okolnog zdravog tkiva. Aplicirana je tumorska doza 50 Gy na cijelu dojku u 25 frakcija po 2 Gy, nakon koje je slijedila «boost» doza na ležište tumora od 12.5 Gy u 5 frakcija po 2,5 Gy korištenjem elektronskog snopa e12 MeV-a linearnog akceleratora. Pacijentica je dobro i bez prekidanja podnijela radioterapiju. Na kontrolnom pregledu nakon 3 i 6 mjeseci, pacijentica je dobro, bez znakova bolesti, uredan je klinički nalaz, bez vidljivih promjena na koži dojke.

KLJUČNE RIJEČI: karcinom dojke, 3-D konformalna radioterapija

INTRODUCTION

3-D conformal radiation therapy is currently recommended as the treatment of choice for breast

carcinoma patients. In 2005, the University Hospital for Tumors, Zagreb, was the first Croatian oncology center that started introducing 3-D conformal radiation therapy, initially only for prostate cancer and then gradually for other tumors, too. Once the equipment required for breast cancer 3-D conformal radiotherapy was available, the University Hospital for Tumors introduced this method also for the treatment of breast cancer patients.

Studies to date showed that modern radiotherapy techniques can significantly improve long term results of breast carcinoma treatments, including overall patients' survival (1-5).

Normal tissues such as the lung and the heart should be spared as much as possible during the treatment of breast carcinoma patients to prevent possible late radiation toxic effects. Standard techniques which utilize two opposed tangential beams cannot, however, properly provide a uniform dose to a nonuniform structure of the breast,

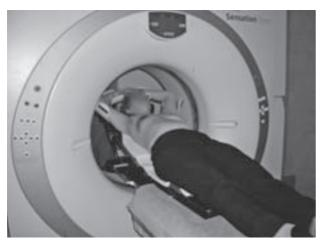

Figure 1. CT scan using immobilization device MED-TEC MT-350

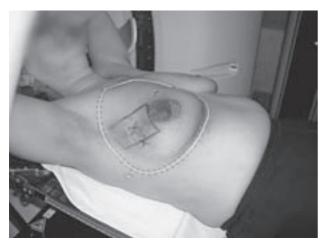

Figure 2. Placing radiopaque markers

resulting in several overdosed and underdosed areas that can cause acute and chronic toxicities in some patients (4, 6-8).

3-D conformal radiotherapy enables proper visualization of organs at risk, and dose-volume histograms (DVH) show the relation between the radiation dose and the risk organ volume, allowing a maximum protection of normal tissues during radiation therapy. 3-D conformal radiotherapy enables a more homogenous dose distribution within the planned target volume (9-15).

PATIENT REPORT

This report describes 3-D conformal radiotherapy in a female breast cancer patient. A postmenopausal patient born in 1953. was admitted to the Department of Radiation Oncology for adjuvant radiotherapy treatment after right breast segmentectomy. Patohistology showed ductal carcinoma in situ grade II (TisN0M0). Following surgery, adjuvant hormonotherapy (Nolvadex tbl. 2x1) and radiotherapy were prescribed.

Standard 2-D simulation was performed, but the field defined included an unacceptably large volume of the lung (CLD > 2.5 cm). In an attempt to minimize the irradiated lung volume and obtain a more homogenous dose distribution, a 3-D conformal radiotherapy planning was performed.

MATERIALS AND METHODS

For breast cancer 3-D conformal radiotherapy the following equipment was used: CT scanner

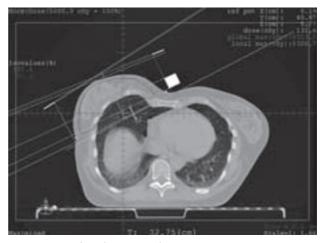

Figure 3. CT slice showing isodose curves

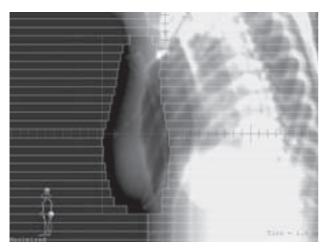

Figure 4. Digitaly reconstructed radiogram (DRR)

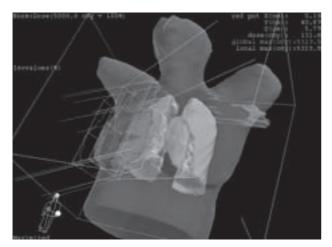

Figure 5. 3-D volume view

Siemens Somatom Sensation Open (bore opening – 82 cm), planning system CMS XiO 4.3.1. Treatment was delivered using Siemens Oncor linear accelerator with MLC – MultiLeaf Collimator equipped with a 41–leaf-pair.

An immobilization device MED-TEC MT-350 was used during CT scanning and irradiation for more precise positioning (Figure 1). The patient was on her back with arms extended above her head and radiopaque markers were placed to define clinical extent of the breast (Figure 2), while CTV was delineated to encompass the whole breast, with a rear margin set on the thoracic wall. The skin on each axial CT slice was delineated as the superficial boundary, while the deep edge of the chest wall and tangential borders of the medial and lateral beams formed the posterior boundary of the irradiated volume, excluding the lung. A 1

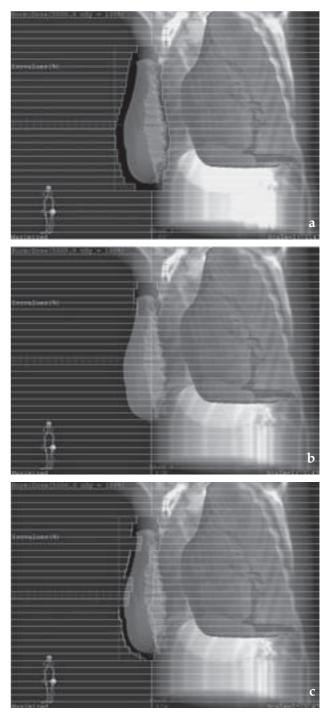

Figures 6 a-c. Beam-eye-views for treatment fields.

cm margin was added to CTV, to compensate for inter- and intra-fraction movements of the CTV. The position of isocenter was chosen in such way to minimise the irradiated volume of the lung. Opposing X6 MV tangential beams on the linear ac-

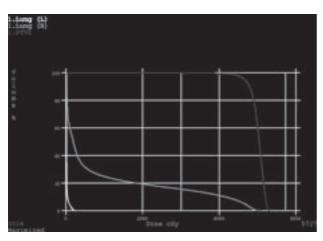

Figure 7. Dose-volume histogram

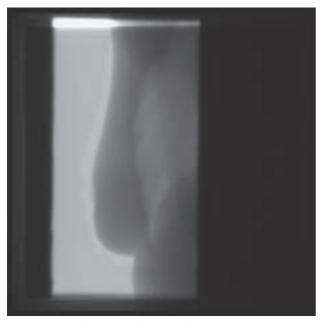

Figure 8. Portal image on linear accelerator

celerator were used. (Figures 4, 5). To compensate for dose irregularities within the PTV, several «patch» fields were used (Figure 6).

The dose-volume histogram (DVH) constraints used with this new system and for this patient were as follows:

- Delivery of the prescribed dose (PD) 50 Gy uniformly by ICRU constraints (max. permitted variation in PTV from 95-107%) (16)
- Lung irradiation
 - less than 10 Gy mean lung dose (MLD)
 - V20 (percentage of ipsilateral lung receiving 20Gy dose) less than 20% (Figure 7)

Compared to the standard 2-D simulation (analyzed subsequently by the same computer system), where MLD was 14 Gy, 3-D conformal radiotherapy produced significantly better dose homogenity and protection of normal tissue. A dose of 50 Gy was delivered to the whole breast in 2 Gy fractions, followed by a supplemental boost to the tumor bed of 12.5 Gy in 2.5 Gy fractions, using electron beams (12 MeV). The position accuracy during therapy was checked and documented at portal images on the linear accelerator (Figure 8).

RESULTS

The patient tolerated the treatment well and without any significant sequelae. Upon treatment completion, only moderate local skin erythema was observed. At control examinations after 3 and 6 months, the patient was well, with no signs of the disease, with normal clinical inspection results and without any changes of the skin.

CONCLUSION

This paper describes the first Croatian experience with breast carcinoma 3-D conformal radiotherapy. The technique is currently becoming a standard method of irradiation for breast carcinoma patients in the University Hospital for Tumors, Zagreb, Croatia.

REFERENCES

- 1. Whelan TJ, Julian J, Wright J, Jadad AR, Levine M. Does locoregional radiation therapy improve survival in breast cancer? A meta-analysis. J Clin Oncol 2000; 18:1220-9.
- 2. De Steene JV, Soete G, Storme G. Adjuvant radiotherapy for breast cancer significantly improves overall survival: the missing link. Radiother Oncol 2000;55: 263-72.
- 3. Early Breast Cancer Trialists' Collaborative Group. Favourable and unfavourable effects on long-term survival of radiotherapy for eraly breast cancer: an overview of the randomised trials. Lancet 2000;355: 1757-70.
- 4. Early Breast Cancer Trialists' Collaborative Group. Effects of radiotherapy and of differences in the extent of surgery for early breast cancer on local recurrence and 15-year survival: an overview of randomised tials. Lancet 2005;366:2087-106.

- Ragaz J, Olivotto IA, Spinelli JJ et al. Locoregional radiation therapy in patients with high-risk breast cancer receiving adjuvant chemotherapy: 20-year results of the British Columbia randomized tria. J National Canc Inst 2005;97:116-126.
- 6. Gyenes G, Fornander T, carlens P et al. Myocardial damage in breast cancer patients treated with adjuvant radiotherapy: A prospective study. Int J Radiat Oncol Biol Phys 1996; 36: 899-905.
- 7. Rutqvist LE, Rose C, Cavallin-Stahl E. A systematic overview of radiation therapy effects in breast cancer. Acta Oncol. 2003;42(5-6):532-45.
- 8. Darby SC, McGale P, Taylor CW, Peto R. Long-term mortality from heart disease and lung cancer after radiotherapy for early breast cancer: prospective cohort study of about 300 000 women in US SEER cancer registries. Lancet Oncol 2005;6:557-65.
- 9. Moore-Higgs GJ. Radiation options for early stage breast cancer. Semin Oncol Nurs. 2006; 22(4):233-41.
- 10. Kim Y, Parda DS, Trombetta MG, Colonias A, Werts ED, Miller L, Miften M. Dosimetric comparison of partial and whole breast external beam irradiation in the treatment of early stage breast cancer. Med Phys. 2007;34(12):4640-8.
- 11. Giraud P, Yorke E, Jiang S, Simon L, Rosenzweig K, Mageras G. Reduction of organ motion effects in IMRT and conformal 3D radiation delivery by using gating and tracking techniques. Cancer Radiother. 2006;10(5): 269-82.

- 12. Vicini FA, Remouchamps V, Wallace M, Sharpe M, Fayad J, Tyburski L, Letts N, Kestin L, Edmundson G, Pettinga J, Goldstein NS, Wong J. Ongoing clinical experience utilizing 3D conformal external beam radiotherapy to deliver partial-breast irradiation in patients with early-stage breast cancer treated with breast-conserving therapy. Int J Radiat Oncol Biol Phys. 2003; 57(5):1247-53.
- Oliver M, Chen J, Wong E, Van Dyk J, Perera F. A treatment planning study comparing whole breast radiation therapy against conformal, IMRT and tomotherapy for accelerated partial breast irradiation. Radiother Oncol. 2007 ;82(3):317-23.
- Kirucuta I C. Target volume selection and delineation in breast cancer conformal radiotherapy. In: Clinical target volumes in conformal and intensity modulated radiation therapy. Gregoire V, Scalliet P, Ang KK (Eds.), Springer Verlag, Berlin, 2004; pp. 121-143.
- Vicini FA, Arthur D, Wong J, Kestin L. Breast cancer. Overview. In: Intensity modulated tadiation therapy. A clinical perspectiove. Mundt AJ, Roeska JC. (Eds.), BC Decker Inc, London, 2005.
- 16. ICRU report 62. Prescribing, recording and reporting photon beam therapy (supplement to ICRU 50), 1999.

Author's address: Lidija Beketić Orešković, MD, PhD, Department of Radiation Oncology, University Hospital for Tumors, Ilica 197, 10000 Zagreb, Croatia